# **KOS Diagnostic Lab**





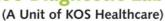

Dr. Vinay Chopra MD (Pathology & Microbiology) Chairman & Consultant Pathologist

Dr. Yugam Chopra MD (Pathology) CEO & Consultant Pathologist

NAME : Mrs. SWARANJEET

**AGE/ GENDER** : 55 YRS/FEMALE **PATIENT ID** : 1601585

**COLLECTED BY** REG. NO./LAB NO. : 012409040025

REFERRED BY **REGISTRATION DATE** : 04/Sep/2024 11:28 AM BARCODE NO. **COLLECTION DATE** : 04/Sep/2024 11:30AM :01516281 CLIENT CODE. : KOS DIAGNOSTIC LAB REPORTING DATE : 05/Sep/2024 10:49AM

**CLIENT ADDRESS** : 6349/1, NICHOLSON ROAD, AMBALA CANTT

#### **CYTOLOGY**

#### FINE NEEDLE ASPIRATION CYTOLOGY (FNAC) OF THYROID GLAND

#### **TEST NAME:**

FINE NEEDLE ASPIRATION CYTOLOGY (FNAC) OF THYROID GLAND

# **CLINICAL HISTORY (IF ANY):**

SITE:

Thyroid swelling

### **NATURE OF SWELLING:**

Firm & diffuse type

## MATERIAL ASPIRATED

Blood mixed fluid

# **MICROSCOPIC EXAMINATION:**

FNAC thyroid swelling show a little colloid & blood in the background. Scattered follicular cells clusters & lymphocytes also present.



CONSULTANT PATHOLOGIST MBBS, MD (PATHOLOGY & MICROBIOLOGY)

DR.YUGAM CHOPRA CONSULTANT PATHOLOGIST



KOS Central Lab: 6349/1, Nicholson Road, Ambala Cantt -133 001, Haryana KOS Molecular Lab: IInd Floor, Parry Hotel, Staff Road, Opp. GPO, Ambala Cantt -133 001, Haryana 0171-2643898, +91 99910 43898 | care@koshealthcare.com | www.koshealthcare.com



# **KOS Diagnostic Lab**

(A Unit of KOS Healthcare)



Dr. Vinay Chopra
MD (Pathology & Microbiology)
Chairman & Consultant Pathologist

Dr. Yugam Chopra
MD (Pathology)
CEO & Consultant Pathologist

NAME : Mrs. SWARANJEET

AGE/ GENDER : 55 YRS/FEMALE PATIENT ID : 1601585

COLLECTED BY : REG. NO./LAB NO. : 012409040025

 REFERRED BY
 : 04/Sep/2024 11:28 AM

 BARCODE NO.
 : 01516281
 COLLECTION DATE
 : 04/Sep/2024 11:30 AM

 CLIENT CODE.
 : KOS DIAGNOSTIC LAB
 REPORTING DATE
 : 05/Sep/2024 10:49 AM

**CLIENT ADDRESS**: 6349/1, NICHOLSON ROAD, AMBALA CANTT

## INTERPRETATION/RESULT:

Suggestive of Goiter with lymphocytic thyroiditis.

\*\*\* End Of Report \*\*\*



DR.VINAY CHOPRA
CONSULTANT PATHOLOGIST
MBBS, MD (PATHOLOGY & MICROBIOLOGY)

DR.YUĞAM CHOPRA CONSULTANT PATHOLOGIST MBBS , MD (PATHOLOGY)



KOS Central Lab: 6349/1, Nicholson Road, Ambala Cantt -133 001, Haryana
KOS Molecular Lab: IInd Floor, Parry Hotel, Staff Road, Opp. GPO, Ambala Cantt -133 001, Haryana
0171-2643898, +91 99910 43898 | care@koshealthcare.com | www.koshealthcare.com